



PATIENT PRESENTING CLINICAL SIGNS

Panther Kenul History: Hyporexia and lethargy past 4 days with no other signs reported.

SPECIES Physical Examination: N/A.

Feline Urinalysis: N/A.

BREED CBC: Eosinophilia and basophilia

DMH Serum Biochemistry: Normal, FIV/FeLV pending.

Radiographic Findings: Normal.

SEX ULTRASONOGRAPHIC EXAMINATION OF THE ABDOMEN

MN *Urinary System*

AGE Small urinary bladder with a normal appearance and thickness of the wall. Normal anechoic urine with no sediment or uroliths evident.

WEIGHT Normal trigone area, proximal urethra, and iliac blood vessels.

12 kg Normal iliac lymph nodes. Ureters not visualized.

Normal renal size, echogenic appearance, cortico-medullary differentiation, blood flow, pelvis, and capsule.

INTERPRETED BY *Reproductive System*

Remo Lobetti, BVSc, MMedVet (Med), PhD, Dipl. ECVIM
N/A.

Adrenal Glands

IMAGING PERFORMED BY Normal shape, echogenic appearance, size, and position.

Dr Matthew Olcha

Spleen

HOSPITAL NAME

East Meadow Veterinary Center Normal size and echogenic appearance. Smooth homogenous parenchyma, smooth curvi-linear capsule, and normal vasculature. No evidence of inflammatory, neoplastic, infarction, or infiltrative changes noted.

REFERRING VET *Liver*

Dr Matthew Center Normal size, echogenic, and portal markings. No nodules or masses evident. Small gall bladder containing normal anechoic bile. Normal thickness and echogenic appearance of the gall bladder wall. Normal bile duct.

INVOICE *Gastrointestinal*

303067 Normal appearance of the stomach, duodenum, ileo-cecal junction, and colon with no loss of layering, normal wall thickness and peristaltic activity, and no distension of the lumen. Prominent hypoechoic appearance of the submucosal layer of the small intestine but with normal thickness, no loss of layering, or distension of the lumen

DATE

6/25/22



PATIENT *Pancreas*

Panther Kenul Normal size and echogenic appearance. Normal echogenic appearance of the mesentery and fat surrounding the pancreas.

SPECIES *Free Abdomen*

Feline No mesenteric lymphadenomegaly.
No ascites.

BREED Intra-abdominal fat accumulation.

DMH

ULTRASONOGRAPHIC FINDINGS

SEX Primary Findings:

- MN
 - Enteropathy?

AGE Secondary Findings:

- 15 years
 - None.

WEIGHT

12 kg

INTERPRETATION OF THE FINDINGS & FURTHER RECOMMENDATIONS

Although the appearance of the small intestine may merely be an incidental and age-related change, inflammatory bowel disease, dietary hypersensitivity, and parasitic enteritis needs to be considered, the latter especially with the eosinophilia and basophilia.

INTERPRETED BY

Remo Lobetti, BVSc,
MMedVet (Med), PhD, Dipl.
ECVIM

Further assessment would be fecal analysis and cobalamin assay, and possibly endoscopy of the upper GI tract with biopsies.

Specific therapy would be dependent on an etiological diagnosis.

IMAGING PERFORMED BY

Dr Matthew Olcha

HOSPITAL NAME

East Meadow Veterinary
Center

REFERRING VET

Dr Matthew Center

INVOICE

303067

DATE

6/25/22



PATIENT

Panther Kenul

IMAGES

Small intestine

SPECIES

Feline

BREED

DMH

SEX

MN

AGE

15 years

WEIGHT

12 kg



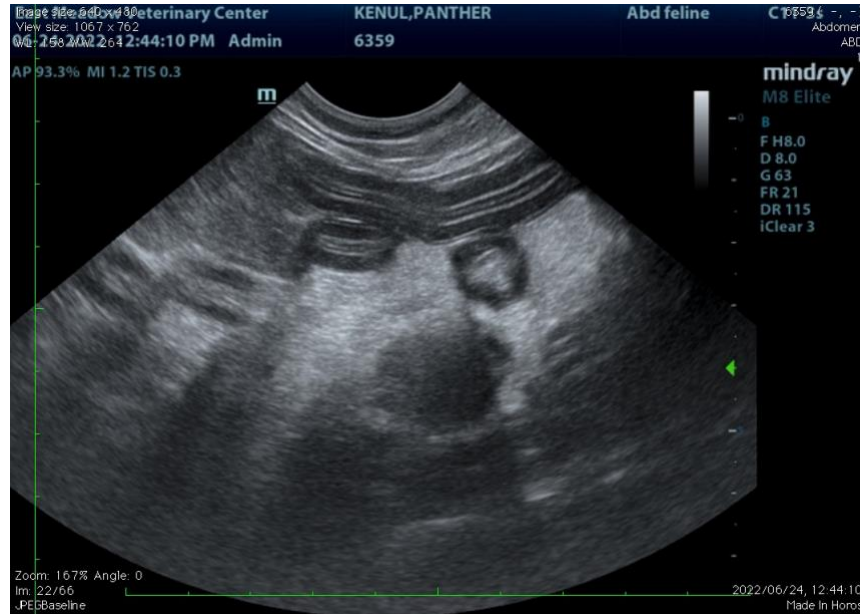

INTERPRETED BY

Remo Lobetti, BVSc, MMedVet (Med), PhD, Dipl. ECVIM

The information and recommendations provided are based on the images provided by the referring veterinarian. No evaluation can be communicated regarding pathology that was not visible in the image/video clips provided.

IMAGING PERFORMED BY

Dr Matthew Olcha

Thank you for this referral. If the clinical or image interpretation does not parallel your findings or if I can be of any further assistance, please contact me.

HOSPITAL NAME

East Meadow Veterinary Center

Remo Lobetti, BVSc, MMedVet (Med), PhD, Dipl. ECVIM (Internal Medicine)
rlobetti@mweb.co.za

REFERRING VET

Dr Matthew Center

INVOICE

303067

DATE

6/25/22